ARP Case Report no 13: What is your diagnosis?

Caso Clínico ARP nº13: Qual o seu diagnóstico?

Ana Catarina Silva

Serviço de Radiologia, Hospital Pedro Hispano, Matosinhos, Portugal

Presentation of the Case

A 73-year-old woman who has been consulting the gynaecologist regarding persistent pelvic pain since last month. No other complaints including systemic symptoms or metrorrhagia.

The ultrasound study showed a large pelvic tumour mass and it was not possible to determine the organ of origin. Values of Ca-125 are normal.

Pelvic MRI was requested for additional characterization of the pelvic mass and to determine the organ of origin.

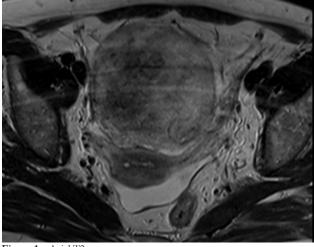

Figure 1 – Axial T2

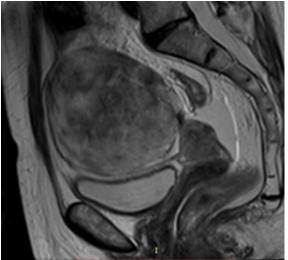

Figure 2 – Sagittal T2

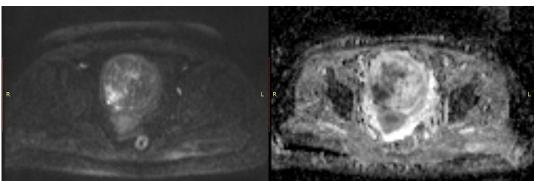

Figure 3 – Diffusion (b 1000) with corresponding ADC

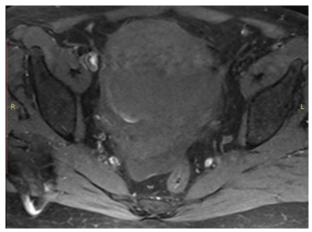

Figure 4 – Axial T1 with fat saturation

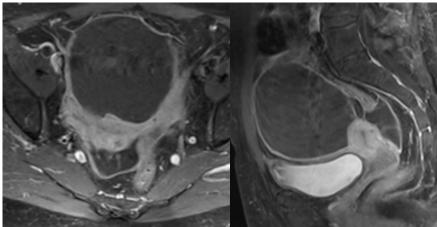

Figure 5 – Axial and sagittal T1 with fat saturation after administration of EV contrast