## Images of Interest / Imagens de Interesse

# Fibrodysplasia Ossificans Progressiva: Stone Man Syndrome

Fibrodisplasia Ossificante Progressiva: "Stone Man Syndrome"

Célia Sousa, Bárbara Viamonte, Alberto Vieira

Serviço de Radiologia do Centro Hospitalar de São João, Porto, Portugal

## Address

Célia Sousa Serviço de Radiologia do Centro Hospitalar de São João, Porto, Portugal Alameda Prof. Hernâni Monteiro 4200-319, Porto email: celia.sousa17@gmail.com

## Abstract

Fibrodysplasia ossificans progressiva (FOP) is an ultra-rare and severely disabling genetic disease characterized by congenital malformations of the great toes and progressive heterotopic ossification that forms qualitatively normal bone. Radiologic evaluation is essential for accurate diagnosis, and also for assessing progression and response to therapy. We present a case and describe the imaging features of a 22-year-old woman with FOP.

#### Keywords

Fibrodysplasia ossificans progressiva; Genetic disorder; Heterotopic ossification.

A fibrodisplasia ossificante progressiva (FOP) é uma doença genética muito rara e gravemente incapacitante, caracterizada por malformações congénitas do hallux e calcificações heterotópicas progressivas que formam osso qualitativamente normal. A avaliação radiológica é essencial para o diagnóstico correto e na avaliação da progressão da doença e da resposta terapêutica. Apresentamos um caso clínico e descrevemos as características imagiológicas de uma mulher de 22 anos com FOP.

#### Palavras-chave

Resumo

Fibrodisplasia ossificante progressiva; Doença genética; Ossificação heterotópicapirata.

A 22-year-old woman with Fibrodysplasia Ossificans Progressiva (FOP), diagnosed when she was 6 years old, presented with multiple heterotopic ossifications (HO) causing esthetic deformity and significant functional impairment. As a consequence, she relied on third parties for her daily basic routines. The patient suffered severe joint stiffness of the limbs and spine, flexion deformity in the hips, dorsolumbar scoliosis, and bilateral hallux valgus. Painful nodules were present in the posterior right thigh and homolateral dorsum, interpreted as flare-ups. She also suffered from restrictive respiratory insufficiency due to deformity and stiffness of the thoracic cage. Radiographs confirmed the presence of widespread HO, especially at the vertebral column, thoracic region, hips, and right knee (Fig. 1). Imaging of the feet showed characteristic findings of this disease: bilateral hallux valgus, shortening

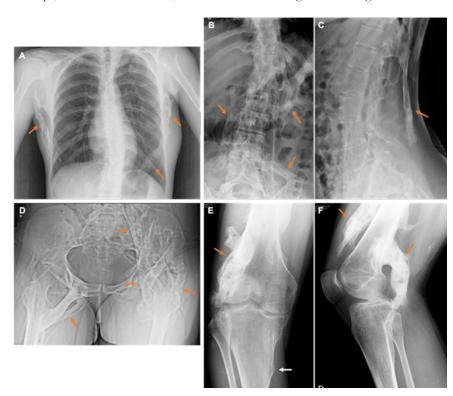

Fig. 1 – Radiographs show the presence of widespread HO (orange arrows) involving the soft tissues of the thoracic region (A), vertebral column (B and C), pelvis and hips (D), and right thigh and knee (E and F). White arrow in image E depicts osteochondroma in proximal tibia. Dorsolumbar scoliosis is also evident. and distal medial protuberance of the first metatarsal, and monophalangism (Fig. 2A). A similar malformation of the right thumb was present (Fig. 2B). Cervical spine imaging revealed tall and narrow vertebral bodies with bridging ossification of the posterior elements and fusion of the facet joints (Fig. 3). Additional findings included shortened and broad femoral necks and osteochondromata in proximal tibias. normal bone and is metabolized via the same process that is observed in normal skeletal tissues.<sup>3</sup>

The most characteristic feature of this disease is HO of the soft tissues that ultimately leads to extra-articular ankyloses. These ossifications have a characteristic anatomical and temporal pattern of progression: axial to appendicular; cranial to caudal; proximal do distal; dorsal to ventral. Typically, the disease progression is episodic, often

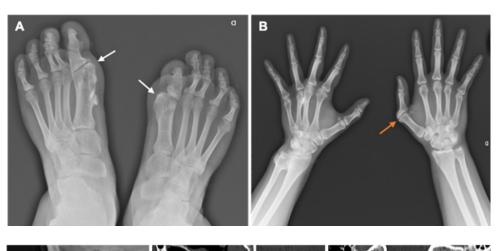

Fig. 2 - Radiograph of the feet (A) depicts bilateral great toe deformities, including shortening and distal medial protuberance of the first metatarsal (white arrows), and segmentation anomaly/ synostosis of the interphalangeal joint, resulting in monophalangism. Radiograph of the hands (B) also shows a similar malformation of the right thumb (arrow), with clinodactvly and distal medial protuberance of the first metacarpal and proximal phalanx. A dysmorphic distal left ulna is also present.

Fig. 3 – Imaging of the cervical column shows tall and narrow vertebral bodies with bridging ossification of the posterior elements (orange arrow) and fusion of the facet joints (white arrows).

FOP is an extremely rare and severely disabling genetic disease, characterized by congenital malformations of the great toes and progressive HO throughout the body. It is an autosomal dominant disease with an estimated prevalence of 1 per 2 million. The average age of onset of HO is 5 years old (ranging from 6 months to 13 years) and the prognosis is poor (life expectancy of approximately 40 years).<sup>1,2,3</sup> FOP most commonly results from spontaneous mutations of the Activin receptor type IA (ACVR1)/ALK2 gene, classically a heterozygous mutation of a guanine to adenine at position 617 (c.617G>A), with a consequent gain of function. ALK2 binds bone morphogenetic proteins (BMPs) and induces heterotopic bone formation in skeletal muscle, tendons, ligaments, fascia, and aponeuroses. The hard tissue formed represents

preceded by minor trauma, iatrogenic interventions or immunological triggers (such as infections). These triggers cause soft tissue swellings and painful nodules (flare-ups), that appear before the formation of ossifications. On imaging, flares appear as swellings of the fascial planes of the muscles, with hyperintensity on fluid sensitive sequences in magnetic resonance imaging (MRI) and marked contrast enhancement, reflecting inflammation and neovascularity (Fig. 4). Malformations in the great toes are present at birth in more than 90% of patients, before the onset of HO. Imaging findings of the feet show bilateral hallux valgus, with distal medial protuberance of the first metatarsal, and segmentation anomaly or synostosis. Similar malformations of the thumbs with clinodactyly can be observed. Vertebral abnormalities are also common, especially in the cervical

> Fig. 4 – MRI shows an example of a flare in the same patient. Coronal STIR (A) and T1 post-contrast images (B) demonstrate hyperintense signal and contrast uptake in the muscles of the anterior compartment of the left thigh (arrows), especially in the rectus femoris muscle. MRI is very sensitive for the detection of flares in FOP, which may precede the development of heterotopic ossification.

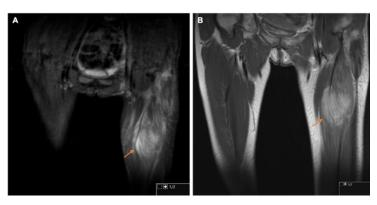

spine, including tall and narrow vertebral bodies, enlarged posterior elements and variable degrees of facet fusion. Additional findings include delay in skeletal maturation, pseudarthrosis, exostosis, shortened and wide femoral necks, and also extra skeletal manifestations (e.g. central nervous system demyelination). Clinicians often fail to associate rapidly developing soft tissue swellings and malformed great toes to FOP.<sup>3</sup> As a consequence, FOP is commonly misdiagnosed as aggressive juvenile fibromatosis,

Received / Recebido 21/01/2020 Acceptance / Aceite 30/04/2020

## Ethical disclosures / Divulgações Éticas

Conflicts of interest: The authors have no conflicts of interest to declare. Conflitos de interesse: Os autores declaram não possuir conflitos de interesse. Financing Support: This work has not received any contribution, grant or scholarship.

Suporte financeiro: O presente trabalho não foi suportado por nenhum subsídio ou bolsa.

*Confidentiality of data:* The authors declare that they have followed the protocols of their work center on the publication of data from patients. *Confidencialidade dos dados:* Os autores declaram ter seguido os protocolos do seu centro de trabalho acerca da publicação dos dados de doentes.

Protection of human and animal subjects: The authors declare that the procedures followed were in accordance with the regulations of the

lymphoedema or soft tissue sarcomas. The recognition of the features of this disease is important, because FOP patients are exceptionally sensitive to trauma. Unnecessary surgeries and biopsies are harmful and trigger additional flares.<sup>1,2</sup> Treatment is focused on prevention and symptoms support, including anti-inflammatory medication (e.g. steroids) for controlling flares. The most common causes of death in FOP patients are cardiorespiratory failure due to restrictive lung disease and pneumonia.<sup>3</sup>

relevant clinical research ethics committee and with those of the Code of Ethics of the World Medical Association (Declaration of Helsinki). *Protecção de pessoas e animais*: Os autores declaram que os procedimentos seguidos estavam de acordo com os regulamentos estabelecidos pelos responsáveis da Comissão de Investigação Clínica e Ética e de acordo com a Declaração de Helsínquia da Associação Médica Mundial.

#### References

1. Bauer AH, Bonham J, Gutierrez L, et al. Fibrodysplasia ossificans progressiva: a current review of imaging findings. Skeletal Radiol. 2018;47: 1043-50.

2. Kaplan FS, Le Merrer M, Glaser DL et al. Fibrodysplasia ossificans progressiva. Best Pract Res Clin Rheumatol. 2008;22:191-205.

3. Katagiri T, Tsukamoto S, Nakachi Y, et al. Recent topics in fibrodysplasia ossificans progressiva. Endocrinol. Metab. 2018;33:331-8.