Radiological Case Report / Caso Clínico

Benign Metastasizing Leiomyoma (BML) diagnosed in the setting of oral squamous cell carcinoma

Leiomioma metastático benigno (LMB) diagnosticado no contexto de carcinoma espinocelular oral

Tiago Paulino Torres¹, Maria João Silva¹, João Praia¹, Pedro Filipe Sousa^{1,2}, Fortunato Vieira³, Yida Fan⁴, Catarina Oliveira¹

¹Serviço de Imagiologia, Centro Hospitalar de Trás-os-Montes e Alto Douro, Vila Real, Portugal

²Serviço de Imagiologia, Centro Hospitalar de Vila Nova de Gaia/Espinho, Portugal ³Serviço de Anatomia Patológica, Centro Hospitalar de Trás-os-Montes e Alto Douro, Vila Real, Portugal ⁴Serviço de Ginecologia e Obstetrícia, Centro

Hospitalar de Trás-os-Montes e Alto Douro, Vila Real, Portugal

Address

Tiago Paulino Torres Centro Hospitalar de Trás-os-Montes e Alto Douro, Serviço de Imagiologia. Avenida da Noruega 5000-508 Lordelo, Vila Real, Portugal e-mail: tiagoptorres@gmail.com

Abstract

Benign metastasizing leiomyoma (BML) is a rare entity characterized by well-differentiated leiomyomas at sites distant from the uterus, representing a rare form of a histological benign tumor with metastasizing behavior. BML is usually diagnosed incidentally, with multiple pulmonary nodules being found in women of reproductive age, usually with previous history of hysterectomy or uterine leiomyoma. In this clinical case, the patient is a 47-year-old woman recently diagnosed with invasive squamous cell carcinoma of the tongue. The tumor was surgically removed and imaging was performed for staging. CT chest scan revealed three round, well-defined, subpleural nodules (one of them presenting cavitary lesion) of uncertain etiology. CT guided biopsy was done and a diagnosis of BML was made. This represents an uncommon incidental diagnosis of BML during cancer staging evaluation, in a patient who had no previous clinical history of uterine leiomyomas and/or hysterectomy.

Keywords

Benign metastasizing leiomyoma; Leiomyoma of uterus; Metastasis; Pulmonary nodules; Squamous cell carcinoma.

Resumo

O leiomioma metastático benigno (LMB) uma entidade rara, caracterizada por leiomiomas bem-diferenciados em topografia distante do útero, representando um tumor raro, histologicamente benigno, comportamento metastático. O LMB é geralmente diagnosticado incidentalmente, observando-se múltiplos nódulos pulmonares em mulheres de idade reprodutiva, geralmente com história de histerectomia ou leiomiomas uterinos previamente identificados. Neste caso clínico, apresentamos uma doente de 47 anos recentemente diagnosticada com carcinoma de células escamosas invasivo do bordo lingual. O tumor foi removido cirurgicamente e foram realizados exames imagiológicos para estadiamento. A TC torácica revelou três nódulos redondos, bem-definidos, subpleurais (um deles apresentando cavitação) de etiologia incerta. Realizou-se biópsia dirigida por TC, diagnosticando-se assim LMB. Este caso clínico incomum representa um diagnóstico incidental de LMB durante a avaliação de estadiamento tumoral, numa doente sem história clínica prévia de leiomiomas uterinos e/ou histerectomia.

Palavras-chave

Leiomioma metastático benigno; Leiomioma uterino; Metástases; Nódulos pulmonares; Carcinoma de células escamosas.

Introduction

Benign metastasizing leiomyoma (BML) is a very uncommon condition, first described by Steiner in 1939,1 characterized by well-differentiated leiomyomas at sites distant from the uterus, representing a rare form of a histological benign tumor with metastasizing behavior.^{2,3} BML is usually seen in women of reproductive age presenting a history of uterine leiomyoma who underwent hysterectomy, which supports the hematogenous and iatrogenic spread of the tumor.^{2,3} However, there have been more uncommon cases of BML lung nodules detected even before hysterectomy^{3,5} as reported in our clinical case. Most pulmonary BMLs are diagnosed incidentally, as most patients are asymptomatic and present multiple, well-circumscribed lung nodules upon imaging study.3,4,6

Case Report

We present a case of a 47-year-old non-smoker, nondrinking Caucasian woman recently diagnosed with invasive squamous cell carcinoma of the tongue (cT2N0Mx). A decision was made to perform right hemiglossectomy with tumor exeresis and radical cervical lymphadenectomy. CT scan of the head, neck and chest were also performed for cancer staging. High resolution CT scan revealed three round subpleural nodules of uncertain etiology, located posterior and inferiorly in the right upper lobe and superiorly in the right lower lobe, measuring 6.8, 8.6 and 9 mm, the latter presenting cavitation. (Figure 1). No hilar or mediastinic lymphadenopathies were observed, and there were no pleural or pericardial effusions. No other remarkable changes were seen in the mediastinum or the lungs. The patient remained asymptomatic. CT guided transthoracic biopsy was required for nodule

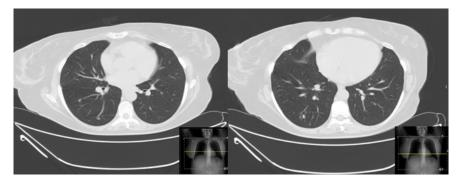

Figure 1 – Axial chest CT scan showing three round subpleural nodules of uncertain etiology, located posterior and inferiorly in the right upper lobe and superiorly in the right lower lobe, measuring 6.8, 8.6 and 9 mm, the latter presenting cavitation.

characterization, and biopsy of the 9 mm cavitary lung nodule (Figure 2) revealed pulmonary parenchyma with mostly preserved alveolar structure, partially occupied by spindle cell proliferation, without pleomorphism, necrotic areas, atypia or mitotic figures.

Immunohistochemical staining showed positivity for smooth-muscle actin, desmin and estrogen and progesterone receptors, while showing negativity for TTF1, AE1/AE3, bcl2 and CD34. The histological findings were

compatible with BML (Figure 3). Due to these findings, the patient (who had no clinical history of known leiomyomas or other gynecological conditions) was referred to gynecological consultation and transvaginal ultrasound examination revealed a heterogeneous uterine wall with two intramural hypoechoic lesions (measuring 12 x 12 mm and 10 x 6 mm) and one subserosal hypoechoic lesion (measuring 54 x 28 mm), suggestive of uterine leiomyomas (Figure 4). The patient underwent hysterectomy and

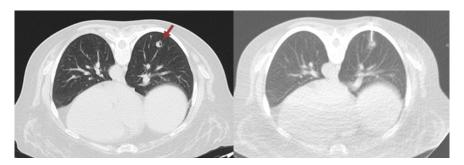

Figure 2 – CT guided transthoracic biopsy of the 9 mm cavitary lung nodule.

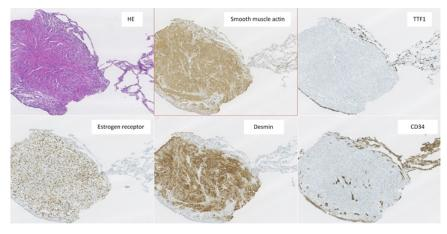

Figure 3 – Pathological findings of transthoracic lung biopsy of the 9 mm cavitary nodule revealed, by H&E staining, pulmonary parenchyma with mostly preserved alveolar structure, partially occupied by spindle smooth cell proliferation, without pleomorphism, necrotic areas, atypia or mitotic figures. Immunohistochemical staining showed positivity for smooth-muscle actin, desmin and estrogen and progesterone receptors, while showing negativity for TTF1, AE1/AE3, bcl2 and CD34. These histological findings were compatible with BML.

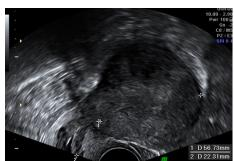

Figure 4 – Transvaginal ultrasound examination revealed a heterogeneous uterine wall with two intramural hypoechoic lesions (measuring 12 x 12 mm and 10 x 6 mm) and one subserosal hypoechoic lesion (measuring 54 x 28 mm), suggestive of uterine leiomyomas. Surgical histopathological study later confirmed this diagnosis.

bilateral adnexectomy, and surgical histopathological study confirmed the diagnosis of multiple uterine leiomyomas, confirming the origin of the BML lesions found in the lungs. The latest postoperative CT chest scan for lung nodules evaluation showed overlapping characteristics, compared to previous imaging studies. As such, these BML lesions remain morphologically and numerically stable. The patient remained asymptomatic and was followed-up in consultation. No surgical or hormonal therapy was performed in regard to BML, and a CT chest scan was scheduled 6 months later to monitor the lesions.

Discussion

BML is a rare entity, with few more than 120 cases described in the literature.^{2,3} This uncommon condition

presents itself with well-differentiated leiomyomas at sites distant from the uterus. The pathogenesis of BML has remained controversial, with different proposed etiologies: hematogenous spread of benign uterine tumor; metastatic low grade leiomyosarcoma; or smooth muscle proliferation in response to hormonal stimulation.^{3,4} The most common sites for metastasis are the lungs, 2,3,8 but extrapulmonary lesions have also been documented, including the lymph nodes, peritoneum, bones, skin, inferior vena cava, brain and heart.4,6 A previous history of hysterectomy for uterine leiomyoma may be indicative of this condition,^{3,8} and the reported time interval between hysterectomy and the detection of lung nodules can range up to 20 years, according to the literature.2 However, BML has also been identified in men² and in patients with lung nodules and no history of uterine fibroids.^{2,3}

Imaging features of BML are non-specific.2 Lung involvement in BML may appear as lung nodules on chest radiography or CT, ranging from solitary sub-centimetric lesions to multiple lesions similar to malignant metastases.^{2,8} The usual presentation is the presence of bilateral, well-circumscribed, non-calcified nodules diagnosed incidentally.^{2,3} Cavitation of these lesions may occur,^{2,3} as in our clinical case. More rarely, pneumothorax may take place, along with occasional cases of miliary pattern and pattern simulating interstitial disease.2 CT and MR imaging studies are often used to detect and describe these pulmonary nodules, which usually present homogeneous enhancement and non-specific appearance.2 As such, a list of differential diagnosis must be taken into account when considering possible BML lung nodules, including lung malignant metastases and, more rarely, infectious pulmonary granulomas, rheumatoid nodules, sarcoidosis and amyloidosis.² In this clinical case, given the previous oncologic diagnosis and no known history of uterine leiomyomas, our main concern was to rule out malignant nature of these lung nodules, due to the possibility of

distant metastases of oral squamous cell carcinoma. ^{9,10} Imaging-guided biopsy is most often required to get a definitive diagnosis.

While most patients remain asymptomatic, symptoms like cough, dyspnea, hemoptysis or chest pain have been described in a few cases.^{3,4,7} Because it's a rare entity, there are currently no guidelines for the treatment of BML, and clinical decision ranges from patient observation to surgical resection or hormonal therapy (selective estrogen receptor modulator, progesterone, aromatase inhibitors, oophorectomy and gonadotropin-releasing hormone analogues).3 The latter therapeutic option is based on the positivity for estrogen and progesterone receptors found in these lesions. This positivity, along with studies showing a monoclonal common origin of both the lung and uterine tumors,³ further supports the hypothesis of hematogenous spread of a benign tumor arising from the uterine smooth muscle.3,4 The clinical course of BML is usually indolent, with cases of spontaneous resolution of BML already described.² However, progression of the pulmonary lesions may occur, leading to pulmonary insufficiency and eventually, death.^{2,3} In this clinical case, because the patient remained asymptomatic, imaging surveillance of the lesions was preferred.

In conclusion, BML is a peculiar entity that displays benign histological features along with metastasizing behavior. Despite its rarity, BML should be considered in the differential diagnosis in asymptomatic middle-aged women usually with a history of hysterectomy and/or uterine leiomyomas, who present solitary or multiple lung nodules. As further proved by our example in this article, this is not always the case, and the patient could present lung BML nodules even before hysterectomy or the diagnosis of uterine fibroids. It's also an entity that should be kept in mind when evaluating the etiology of lung nodules, particularly when trying to rule out malignant metastases.

Received / Recebido 03/07/2020 Acceptance / Aceite 21/11/2020

Ethical disclosures / Divulgações Éticas

Conflicts of interest: The authors have no conflicts of interest to declare. Conflitos de interesse: Os autores declaram não possuir conflitos de interesse. Financing Support: This work has not received any contribution, grant or scholarship.

Suporte financeiro: O presente trabalho não foi suportado por nenhum subsídio ou bolsa.

Confidentiality of data: The authors declare that they have followed the protocols of their work center on the publication of data from patients. Confidencialidade dos dados: Os autores declaram ter seguido os protocolos do seu centro de trabalho acerca da publicação dos dados de doentes. Protection of human and animal subjects: The authors declare that the procedures followed were in accordance with the regulations of the relevant clinical research ethics committee and with those of the Code of Ethics of the World Medical Association (Declaration of Helsinki). Protecção de pessoas e animais: Os autores declaram que os procedimentos seguidos estavam de acordo com os regulamentos estabelecidos pelos responsáveis da Comissão de Investigação Clínica e Ética e de acordo com a Declaração de Helsínquia da Associação Médica Mundial.

References

1. Steiner PE. Metastasizing fibroleiomyoma of the uterus: Report of a case and review of the literature. Am J Pathol. 1939;15:89-110.

- 2. Fasih N, Alampady K, Shanbhogue P, et al. Leiomyomas beyond the uterus: unusual locations, rare manifestations. Radiographics. 2008;28:1931-48.
- 3. Khan M, Faisal A, Ibrahim H, Barnes T, VanOtteren GM. Pulmonary benign metastasizing leiomyoma: A case report. Respir Med Case Reports. 2018:24:117-21
- 4. Desheng Fan XY. Pulmonary benign metastasizing leiomyoma: A case report. Int J Clin Exp Pathol. 2014;7:7072-5.
- 5. Chen S, Liu RM, Li T. Pulmonary benign metastasizing leiomyoma: A case report and literature review. J Thorac Dis. 2014;6:92–8.
- 6. Rege AS, Snyder JA, Scott WJ. Benign metastasizing leiomyoma: A rare cause of multiple pulmonary nodules. Ann Thorac Surg [Internet]. 2012;93:e149-51.
- 7. Kwon Y II, Kim TH, Sohn JW, Yoon HJ, Shin DH, Park SS. Benign pulmonary metastasizing leiomyomatosis: Case report and a review of the literature. Korean J Intern Med. 2006;21:173-7.
- 8. Ni Y, Shi G, Wan H, Shen J, Jiang X, Yuan F. Pulmonary benign metastasizing leiomyoma: case report and review of the literature. Clin Exp Obstet Gynecol. 2012;39:249-51.
- 9. Jerjes W, Upile T, Petrie A, Riskalla A, Hamdoon Z, Vourvachis M, et al. Clinicopathological parameters, recurrence, locoregional and distant metastasis in 115 T1-T2 oral squamous cell carcinoma patients. Head Neck Oncol. 2010;2:1-21.
- 10. Chernock RD, Lewis JS. Approach to metastatic carcinoma of unknown primary in the head and neck: squamous cell carcinoma and beyond. Head Neck Pathol. 2015;9:6-15.