

Magnetic Resonance Imaging of Common and Uncommon Peroneal Tendons Disorders

Patologias Comuns e Incomuns dos Tendões Peroneais em Ressonância Magnética

Beatriz Flor-de-Lima¹, Miguel Castro¹, Ana Sofia Costa², Nuno Brito³, António J. Madureira¹

¹Department of Radiology, Centro Hospitalar
Universitário de São João, Porto, Portugal
²Department of Radiology, Hospital Professor
Doutor Fernando Fonseca, Amadora, Portugal
³Foot and Ankle Unit, Orthopaedic
Department, Trofa Saúde Hospital, Porto,
Portugal

Address

Beatriz Flor-de-Lima
Serviço de Radiologia, Centro Hospitalar e
Universitário de São João
Alameda Prof. Hernâni Monteiro,
4200-319 Porto
e-mail: beatrizflordelima@hotmail.com

Received: 27/11/2021

Accepted: 14/12/2021

Published: 29/04/2022



Abstract

The peroneus brevis and peroneus longus tendons act as dynamic lateral ankle stabilizers. These tendons can present several variants that may predispose to tendon stress or be misdiagnosed as tendon tears. Moreover, the peroneal tendons can be affected by several conditions: some associated with the tendons themselves (tendinosis, tendons tears and intratendinous ganglion cysts) and others related to the tendon sheaths (such as tenosynovitis and pigmented villonodular synovitis). Lastly, other disorders are related to laxity or injury of the superior peroneal retinaculum (SPR), the most important structure concerning peroneal tendon stability. Some peroneal disorders are often clinically overlooked and magnetic resonance imaging (MRI) is an essential tool in the assessment of patients with recurrent lateral ankle complaints. Our goal is to review and illustrate common and uncommon peroneal anatomical variants and disorders that can be found on MRI studies.

Keywords

Peroneal tendons; Magnetic resonance imaging; Anatomical variants; Peroneal disorders.

Resumo

Os tendões peroneais curto e longo atuam como estabilizadores laterais dinâmicos do tornozelo. Estes tendões podem apresentar diversas variantes, sendo que algumas predis põem ao desgaste do tendão ou podem mimetizar roturas tendinosas. Além disso, os tendões peroneais podem ser afetados por diversas patologias: algumas associadas aos próprios tendões (tendinose, rotura dos tendões e quistos ganglionares intratendinosos) e outras relacionadas com a bainha tendinosa (como tenossinovite e sinovite vilonodular pigmentada). Por fim, outras condições estão relacionadas com a laxidão ou lesão do retináculo peroneal superior (RPS), a estrutura mais importante na estabilidade dos tendões peroneais. Algumas patologias dos tendões peroneais passam despercebidas clinicamente e a ressonância magnética (RM) é uma ferramenta essencial na avaliação dos doentes com queixas recorrentes do compartimento lateral do tornozelo. O nosso objetivo é rever e ilustrar variações anatómicas comuns e incomuns dos tendões peroneais, assim como diversas patologias que podem ser encontradas em estudos de ressonância magnética.

Palavras-chave

Tendões peroneais; Ressonância magnética; Variantes anatómicas; Patologia.

Background

The peroneus brevis (PB) and the peroneus longus (PL) tendons are the primary lateral ankle stabilizers and can show several associated anatomical variants. Some variants predispose to peroneal injury and, thus, must be recognized. Peroneal lesions are often overlooked when patients present with lateral ankle complaints.^{1,2} It is essential to recognize them, to prevent further ankle dysfunction³ and to allow a safe return to physical activity.⁴

This article intends to review and illustrate the normal anatomy of the peroneal tendons, as well as its anatomical variations. We also describe the imaging features of common and uncommon disorders that can affect the peroneal tendons.

Anatomy of the peroneal tendon complex

The peroneal tendon complex is in the lateral compartment of the leg and foot and includes the PB and PL muscles and tendons, the common peroneal tendon sheath, and the superior and inferior peroneal retinaculum (Fig. 1).^{5,6} The PB muscle originates from the distal two-thirds of the lateral fibula and the adjoining intermuscular septa and its tendon inserts on the lateral tubercle of the base of the fifth metatarsal. The PL muscle arises from the lateral condyle of the tibia, the head and proximal two-thirds of the lateral fibula, the intermuscular septa, and the adjacent fascia; its tendon courses medially, crossing the calcaneocuboid joint and coursing along the sulcus at the inferolateral aspect of the cuboid bone in the cuboid canal, and inserts on the plantar lateral surface of the medial cuneiform and the plantar lateral surface of the base of the first metatarsal.^{5,6} The peroneal muscles are innervated by the superficial peroneal nerve and supplied by the peroneal artery.^{5,7} Their

primary role is eversion of the foot and plantar flexion and they have a secondary function as an essential stabilizer of the lateral aspect of the ankle joint.⁶

At the ankle joint, the PB and PL tendons are situated in the retromalleolar groove, where the PB tendon is anteromedial to the PL tendon, and share a common synovial sheath (Fig. 1). The common synovial sheath splits at the level of the peroneal tubercle into two separate sheaths enclosing their respective tendons deep to the inferior peroneal retinaculum, with the PB tendon coursing superiorly to the PL tendon.

The peroneal retinacula are fibrous bands that stabilize the PB and PL tendons as these tendons cross the lateral aspect of the ankle (Fig. 1). The SPR is a short band that extends from the posterior ridge of the lateral malleolus, running posteriorly and inferiorly to the lateral surface of the calcaneus. The inferior peroneal retinaculum (IPR) extends from the posterior lateral rim of the sinus tarsi in continuation with the inferior extensor retinaculum to the lateral aspect of the calcaneus below and onto the retrotrochlear eminence. Some of its fibers fuse with the periosteum on the peroneal tubercle of the calcaneus, creating a septum between the PB tendon superiorly and the PL tendon inferiorly.^{5,7}

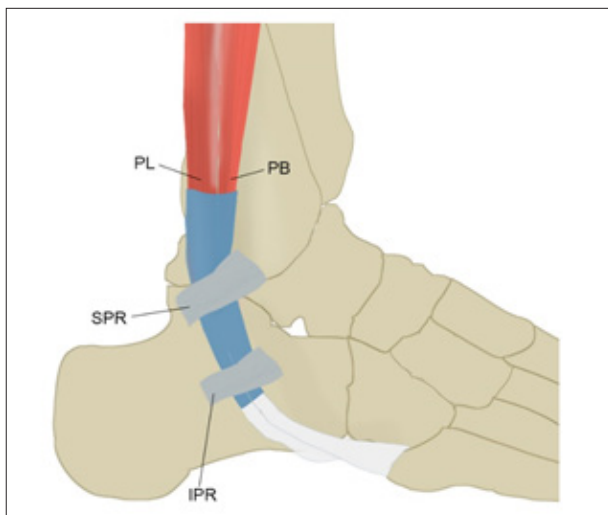

Figure 1 – Illustration of the peroneal tendon complex. The PL (peroneus longus) and PB (peroneus brevis) tendons run posteriorly to the lateral malleolus. The PB tendon inserts on the base of the fifth metatarsal, whereas the PL tendon runs medially to insert on the medial cuneiform and base of the first metatarsal. The peroneal tendons are stabilized by the SPR (superior peroneal retinaculum) and IPR (inferior peroneal retinaculum).

MR imaging technique

Magnetic resonance imaging (MRI) has a crucial role in the evaluation of the peroneal tendons. In our institution, MRI is performed in 1.5-T or 3-T systems, with the patient in the supine position and with the foot in 20° plantar flexion. A brief description of our protocol is listed in table 1. Imaging is performed in the axial, coronal, and sagittal planes. The morphology and relative position of the peroneal tendons are best characterized in the axial plane. The axial plane is also the best plane to assess the morphology of the SPR. The coronal and sagittal planes are helpful as a complement. Contrast is used if infection is suspected or to distinguish a solid from a cystic ankle mass.

Table 1 – Imaging protocol for ankle MRI used in our institution

	Sagittal T1	Sagittal STIR (inversion time 160 -220 ms)	Axial PD	Axial T2 FS	Coronal T2 FS	Coronal DP
Maximum FOV (cm)	16	16	14	14	16	16
Slice thickness (mm)	3	3	3.5	3.5	3	3
Spacing (mm)	3.6	3.6	4.2	4.2	3.3	3.3
Contrast	No	No	No	No	No	No

FOV- field-of-view; PD- proton density; STIR-Short-T1 Inversion Recovery; FS- fat-suppressed

Peroneal tendon pathology

1. Anatomical variants

Several ankle anatomical variants can be seen in asymptomatic subjects. Some predispose to peroneal pathology by causing overcrowding of the peroneal groove and, therefore, must be documented.⁸

Low-lying peroneus brevis muscle belly

Low-lying PB muscle belly is a common anatomical variant, present in up to 33% of the population. Since it causes retinaculum laxity, it is a potential cause of peroneal injuries, such as PB tears and intrasheath peroneal subluxation.⁹ The muscle belly of the PB frequently extends below the peroneal groove in asymptomatic patients;¹⁰ therefore, a low lying muscle belly (Fig. 2) must be considered only if it extends more than 15 mm below the fibular tip.⁸

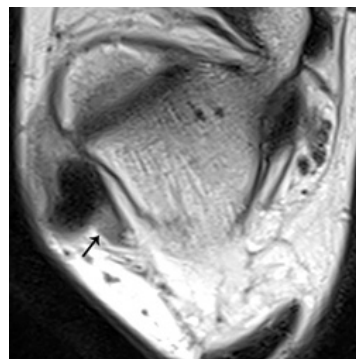

Figure 2 – Low-lying PB muscle belly. Axial MR proton-density (PD)-weighted image (WI) reveals PB muscle belly (arrow) below the ankle joint level.

Peroneus quartus muscle

The peroneus quartus muscle is an accessory muscle that originates in the lower leg and inserts in the lateral hindfoot.¹⁰ It is present in 5.2%¹¹ to 21.7% of the population.¹² The peroneus quartus arises at the level of the distal fibula, in most cases from the PB muscle belly.¹² Its insertion is highly variable but is commonly on the retrotrochlear eminence of the calcaneus.¹³ Other described insertions include the base of the fifth metatarsal, the inferior extensor retinaculum, and the cuboid bone.¹¹ The presence of peroneus quartus is mostly asymptomatic, but it is a potential cause of groove overcrowding.¹⁰ On imaging, the peroneus quartus is seen as a muscle belly or tendon running posteromedially to the peroneus brevis (Fig. 3), separated from the remaining peroneal tendons by fat.¹⁴

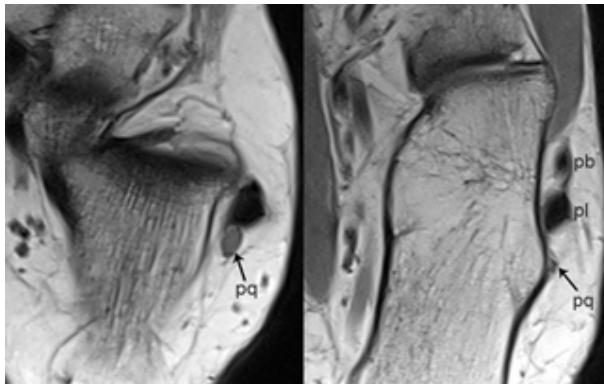

Figure 3 – Peroneus quartus. Axial MR PD-WI show an accessory peroneus quartus muscle (pq) inserting in the lateral calcaneus, posteriorly to the peroneus longus (pl) and peroneus brevis (pb) tendons.

Variants of the insertion of the PB tendon

Some reports have described anatomical variability in the distal insertion of the PB tendon.¹⁵ These variants include insertion on the peroneal tubercle,¹⁶ on the lateral wall of the calcaneus distally to peroneal tubercle,¹⁷ and the retrotrochlear eminence (Fig. 4). These variants must be recognized to avoid a misdiagnosis of a distal PB tendon tear.

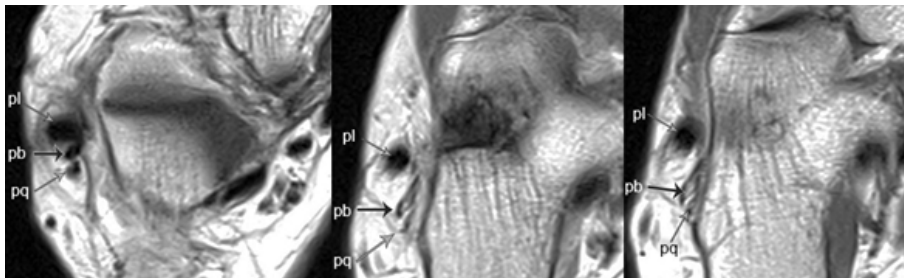

Figure 4 – Variant of the PB tendon insertion (retrotrochlear eminence). Axial MR PD-WI show an abnormally positioned PB tendon (pb-black arrow), located posteriorly to the PL tendon (pl) and with a variant insertion on the retrotrochlear eminence. Furthermore, a peroneus quartus (pq) muscle is also seen, posteriorly to the PB tendon.

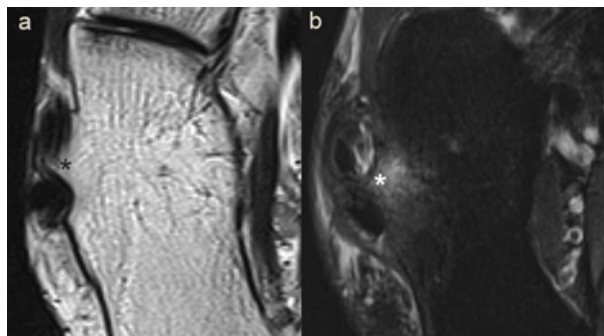

Figure 5 – Hypertrophic peroneal tubercle. Axial MR T2-WI (a) and T2-WI with fat saturation (b) show a prominent peroneal tubercle (*), separating the PB tendon (anteriorly) from the PL tendon (posteriorly). There is underlying bone marrow edema.



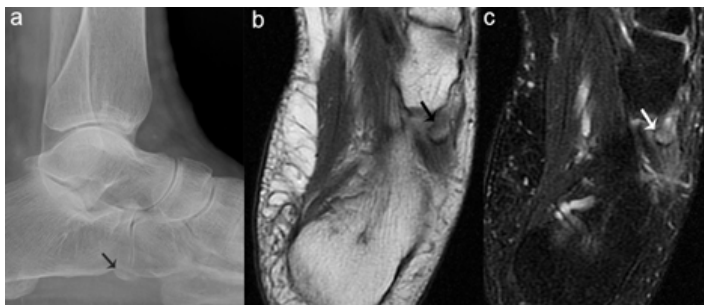

Hypertrophic peroneal tubercle

The peroneal tubercle is a bony protuberance that can be seen along the lateral calcaneus in some patients.¹⁴ In a study of 65 asymptomatic volunteers, a peroneal tubercle was found in 55% of the ankles.⁸

It is located inferiorly to the lateral malleolus¹⁸ and divides the peroneal tendons distally to the fibula's tip. It is considered enlarged when it measures more than 5mm.^{6,8,15} This abnormality can be congenital or acquired²⁰ and is found in 20% of the population. It is essential to recognize it because it predisposes to tenosynovitis and longitudinal peroneal tendon tears,^{21,22} particularly of the PL tendon.²³ On MRI, concomitant bone marrow edema can be present (Fig. 5) due to tendon attrition or secondary to hypervascularization of the underlying tendinous sheath.^{19,24}

Os peroneum

The os peroneum is a sesamoid bone localized in the PL tendon, at the level of the calcaneocuboid joint.^{25,26} Its ossified form can be seen in 2 to 26 % of the population.²⁷ In 30% of the cases, the os peroneum can be multipartite or bipartite.²⁸ In most patients, it is asymptomatic, but impingement can occur in some patients, mainly if it is hypertrophic or due to overuse.²⁹

When present, the os peroneum is depicted as a structure with bone marrow signal within the PL tendon. Caution is required in order not to misdiagnose it as a PL tear at first glance.¹⁰

The painful os peroneum syndrome (POPS) was initially described by Sobel et al.,³⁰ and is caused by several disorders related to this ossicle. These include fractures of the os peroneum, diastasis of a multipartite ossicle; tear of the PL tendon proximal or at the level of an os peroneum; and PL or os peroneum entrapment caused by an enlarged peroneal tubercle. These conditions clinically present as lateral pain over the os peroneum or the cuboid bone.

MR is the gold standard in the diagnosis of POPS. It can show bone marrow edema at the os peroneum (Fig. 6) or at the level of the cuboid bone, in association with edema of

Figure 6 – Os peroneum. Lateral ankle x-ray (a) and axial MR PD-WI (b) and T2-WI with fat saturation (c) show an os peroneum (arrows) at the level of the calcaneocuboid joint, with associated bone marrow edema (seen on c).

the surrounding soft tissues, seen as high signal intensity on fluid-sensitive sequences.²⁹

Conservative management is the initial treatment for most conditions causing POPS. When it fails, patients must undergo surgery which, in most cases, includes excision of the os peroneum and repair/tenodesis to correct the resulting gap.³¹

2. Intrinsic tendon pathology

Tendinosis/tendinopathy

Most peroneal tendinosis/tendinopathy cases are due to chronic overuse, but they can also occur in the setting of acute traumatic injuries. Conditions that cause peroneal groove overcrowding, such as peroneal tubercle hypertrophy and peroneus quartus muscle, increase the risk of peroneal tendinosis.^{4,32} Chronic ankle instability with repetitive inversion is also a risk factor for peroneal tendinopathy. Due to its position in the retromalleolar groove, the PB tendon has a higher risk of developing tendinopathy than the PL tendon.⁴ A pes cavus deformity also increases the stress over the peroneal tendons,³³ but it is typically associated with PL tendinosis.

Patients present with pain and edema along the peroneal tendons. In PB tendinosis, pain is typically described at the level of the fibular tip whereas if the PL is involved, soreness is referred usually below the retromalleolar groove. These symptoms can be caused by provocative tests such as attempts of dorsiflexion and eversion of the foot.³⁴

On imaging, the affected tendon appears enlarged and heterogeneous (Fig. 7). Concomitant tenosynovitis or ligament damage may also be present.³⁵

Treatment of peroneal tendinosis/tendinopathy relies initially on conservative measures, such as anti-inflammatory therapy associated with rest. If there is associated ankle instability, physical therapy must be initiated to strengthen the muscles and improve articular range of motion.³⁶ In cases of hindfoot malalignment, the initial treatment includes the use of corrective orthotic. If the symptoms persist despite it, surgery may be required.³⁷



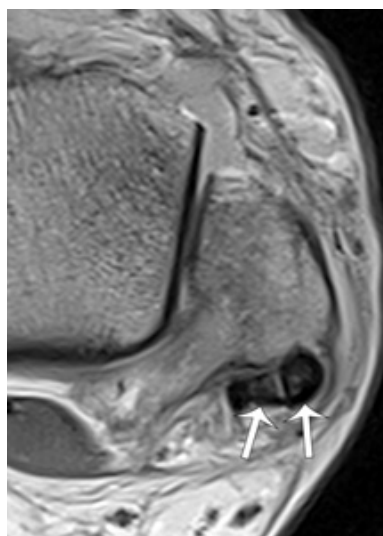

Figure 7 – Tendinosis of both peroneal tendons. Axial MR PD-WI shows thickening and heterogeneity of both peroneal tendons (arrows). Diffuse edema of the soft tissues is also seen.

Tears

Some systemic conditions increase the risk of peroneal tendon tears, such as diabetes mellitus, collagen vascular diseases, and steroid intake.³⁸

Similarly to tendinosis, tears of the PB are more common than those of the PL tendon because the first gets entrapped between the retromalleolar sulcus and the PL tendon.¹³ Although PB tendon tears can be acute, most of them are chronic.³⁹ Acute peroneal tears are more common in young athletes,⁴⁰ in the setting of severe inversion lateral sprains or fractures.^{2,34}

Degenerative tears can be caused by repetitive subluxation, either due to retinaculum damage or secondary to conditions that cause groove overcrowding.^{2,41} These include several anatomical variants such as a convex or flat fibular groove, a low-lying PB muscle belly, and the presence of a posterolateral fibular spur.¹ Thus, PB tendon tears are most common at the level of the retromalleolar groove.⁴²

Isolated tears of the PL tendon are uncommon³⁴ and mostly degenerative. Those tears occur typically in the presence of an os peroneum,^{2,41} distally or at the level of the ossicle in the cuboid groove.⁴¹ The presence of a cavus foot deformity also increases the risk of a PL tear.⁴³

Peroneal tendon tears are often overlooked and sometimes misdiagnosed as sprains since they present with vague symptoms, such as ankle edema and retrofibular pain.^{35,44,42}

On MRI, the torn peroneus brevis tendon typically appears with a C-shape on the axial plane, partially encasing the PL tendon at the malleolus.^{35,40} Other findings that suggest peroneal tears are tendon splitting into two hemitendons (Fig. 8), tendon discontinuity (Fig. 9), or an abrupt modification of the tendon caliber.³⁵

Lamn et al.⁴⁵ reported that MRI has a sensitivity and a specificity of 83% and 75%, respectively, in the detection of PB tears, confirmed by surgery. Thus, it is essential to always correlate MRI results with adequate physical examination.^{35,46} Peroneal tendons are particularly susceptible to magic angle artifacts, especially in the inframalleolar region, in sequences with a short echo time. This can mimic a tendon tear in MRI and be the cause of a high number of false positives.^{10,40,47}

The management of peroneal tendon tears relies on conservative treatment, encompassing rest and activity modification. If conservative treatment fails or if the patient is an athlete, surgical treatment is indicated,^{1,34,39} involving tendon debridement, tubularization, tenodesis, or autograft.²¹ Retinaculum repair and correction of underlying anatomical abnormalities or fractures may also be required.⁴

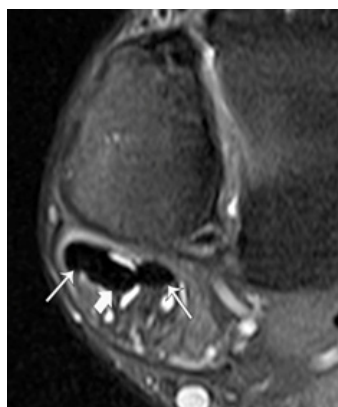

Figure 8 – Longitudinal split PB tendon tear. Axial MR T2-WI with fat saturation shows a longitudinal split of the PB into two hemitendons (thin arrows), that encircle the PL tendon (thick arrow).

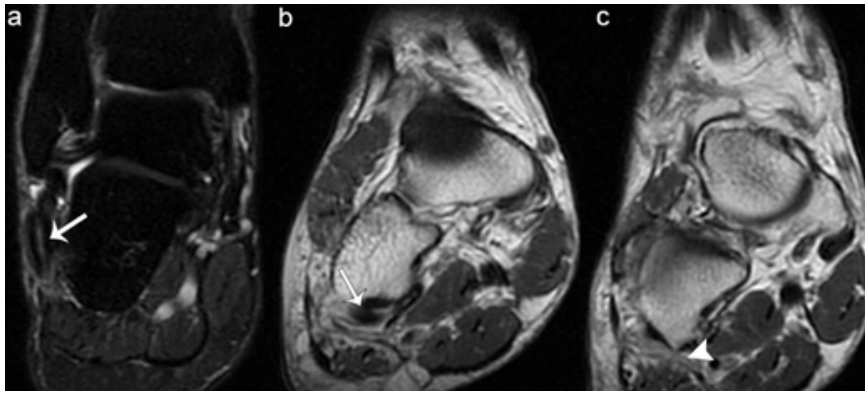

Figure 9 – Complete PL Tear. Coronal MR T2-WI with fat saturation (a) and PD-WI (b and c) show a heterogeneous PL tendon (arrow). Distally, the PL tendon is not seen in the cuboid tunnel (arrowhead).

Intratendinous ganglion cysts

Ganglion cysts are benign cystic lesions that appear in the connective tissue of tendon sheaths, bone, and muscles. Although rare, intratendinous ganglion cysts can also occur.⁴⁸ Intratendinous ganglion cysts are believed to be secondary to degeneration and are more commonly seen in the wrist than in the ankle.⁴⁹

On the ankle, ganglionic cysts can present as a lump or cause neurological symptoms if the peroneal nerve is compressed.⁵⁰

On MRI, intratendinous ganglion cysts present as a well-defined cystic lesion within a tendon, with high signal intensity on T2-WI (Fig. 10) and peripheral rim enhancement.⁴⁸ MRI can help to define the extension and aid in surgical planning.⁵¹

The treatment of ganglionic cysts usually relies on surgical resection.⁵²

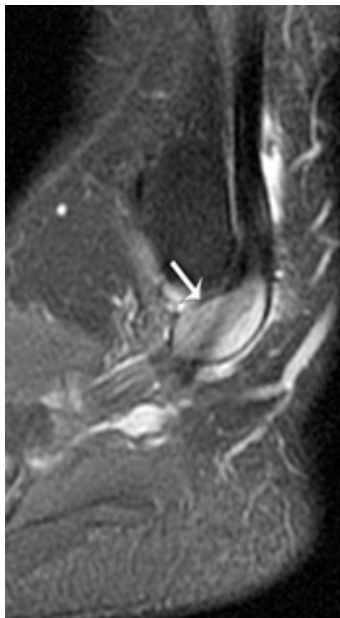

Figure 10 – Intratendinous ganglion cyst of the peroneus brevis tendon. Sagittal MR T2-WI with fat saturation shows a cyst lesion (arrow) within the peroneus brevis tendon, with homogenous high-signal intensity.

On imaging, tenosynovitis is depicted as fluid within the tendon sheath (Fig. 11). However, a small amount of fluid may be expected at the common peroneal tendon sheath in normal tendons.^{10,46} A calcaneofibular ligament injury may also lead to the presence of fluid in the peroneal tendon sheath, so the integrity of this ligament must be carefully assessed.⁵⁵

Conservative treatment of tenosynovitis is usually effective and includes immobilization in association with ice and anti-inflammatory drugs. Surgery is indicated if conservative treatment fails.⁴³

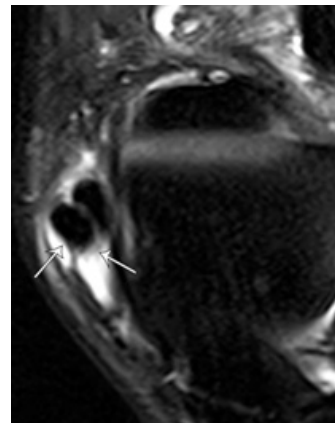

Figure 11 – Tenosynovitis of the peroneal tendons. Axial MR T2-WI with fat saturation reveals a considerable amount of fluid (arrow) in the tendinous peroneal sheaths. There is also tibiotalar joint effusion.

3. Tendon sheath pathology

Tenosynovitis

Peroneal tenosynovitis may be caused by infection, systemic arthropathies such as rheumatoid arthritis and by repetitive tendon stress.^{53,32} It presents typically as pain and tenderness along the peroneal tendon territory.³⁴

Tenosynovitis is most commonly seen in the common peroneal tendon sheath but can also be seen in each sheath individually. In cases of POPS, the PL tendon sheath is typically affected without the involvement of the PB tendon.⁴

Pigmented villonodular synovitis (PVS)

PVS is characterized by an abnormal proliferation of the synovial villi, affecting synovium, tendon synovial sheaths, and bursae. Its etiology is unknown, and it can be classified in two forms: focal and diffuse.^{56,57,58} The focal process that affects tendons is also termed tenosynovial giant cell tumor.⁵⁹ It is more common around the knee,⁵⁸ whereas PVS of the foot and ankle corresponds to less than 10% of the cases.⁶⁰

The diagnosis of PVS of the ankle is often delayed since symptoms are nonspecific.⁵⁸ It presents typically as a painful mass, and joint edema may also be present.⁶¹

MRI is the gold standard in the diagnosis of PVS.⁵⁶ On T1-WI, the thickened synovium has low to intermediate signal intensity and low signal intensity on T2-WI. The typical feature is the presence of blooming artifact on gradient echo sequences (Fig. 12) due to hemosiderin deposition. Occasionally fibrous septa, hypointense on both T1 and T2-WI may be seen.^{51,56,61}

The treatment of ankle PVS may be challenging, and it is associated with a high recurrence rate.^{57,58} In some cases, surgery associated with radiotherapy is required.⁶⁰

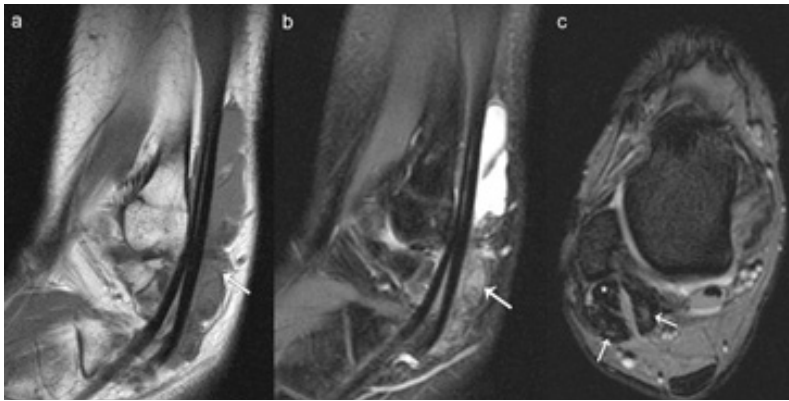

Figure 12 – Pigmented villonodular synovitis of the peroneal tendons. Sagittal MR T1-WI (a) and T2-WI with fat saturation (b) show frond-like thickened synovium with low signal intensity (arrows). There is also fluid within the peroneal tendon sheath (c). Axial MR GRE (gradient recalled echo) T2*-WI (c) shows significant blooming artefact (arrows) surrounding the peroneal tendons (*).

4. Retinaculum pathology and instability

Subluxation and dislocation

Peroneal dislocation and recurrent subluxation are mainly consequences of either injury or increased laxity of the SPR. ^{4,55,62,63} Other risk factors for peroneal subluxation are a convex retromalleolar groove and calcaneus varus. ¹³

Peroneal dislocation can be acute or chronic. The injury mechanism typically described in acute dislocations is dorsiflexion and ankle inversion, with a sudden contraction of the peroneals. ^{4,13} It is more common in athletes who practice sports associated with “cutting” movements, such as ski, soccer, and football. ^{3,34} Acute subluxation can mimic an ankle sprain at presentation in these cases, ^{34,62,64} with pain and ecchymosis.

Chronic dislocation is associated with recurrent inversion sprains and instability. Patients with a chronic subluxation may describe a “snapping” sensation that can be reproduced with provocative maneuvers. ³⁴

The relationship of the peroneal tendons with the retromalleolar groove and the integrity of the SPR are best depicted on axial MR images. ⁵⁵ The Oden modification of the Eckert classification divides SPR injuries into four grades (Fig. 13). Type I lesions are the most common and consist of stripping off of the periosteal attachment of the SPR at the peroneal groove, creating a pouch where the peroneal tendons can dislocate into (Fig. 14). In type

II lesions, there is a tear of the SPR at its attachment in the fibula (Fig. 15). Type III lesions are characterized by an avulsion fracture of the distal fibula where the SPR attaches to the lateral malleolus. This is the second most common type of SPR injury. Finally, in type IV lesions, there is a tear of the posterior attachment of the SPR. ⁶⁵

Conservative treatment must be considered after acute dislocation in non-athletes, consisting of reduction followed by immobilization. However, surgical repair is required

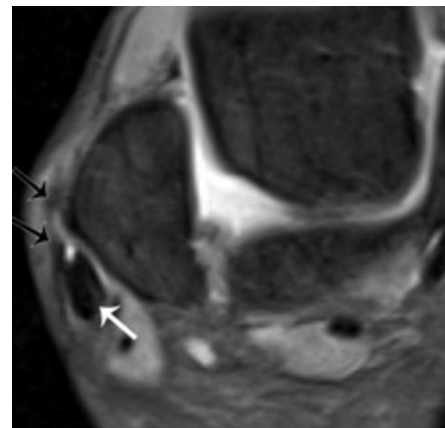

Figure 14 – Type I SPR injury. Axial MR T2-WI with fat saturation shows stripping of the SPR (black arrow), at its insertion in the fibula, resulting in subluxation of the peroneal tendons (white arrow). There is also tibiotarsal joint effusion and diffuse edema of the soft tissues.

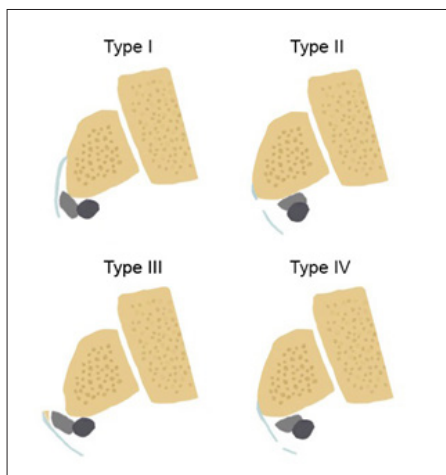

Figure 13 – Illustration of the Oden modification of the Eckert classification of SPR injuries. Type I - stripping off the attachment of the SPR at the fibular groove, forming a pouch where the peroneal tendons can dislocate into. Type II - tear of the SPR at its attachment in the fibula. Type III - avulsion fracture of the distal fibula, where the SPR inserts. Type IV - tear of the posterior attachment of the SPR.

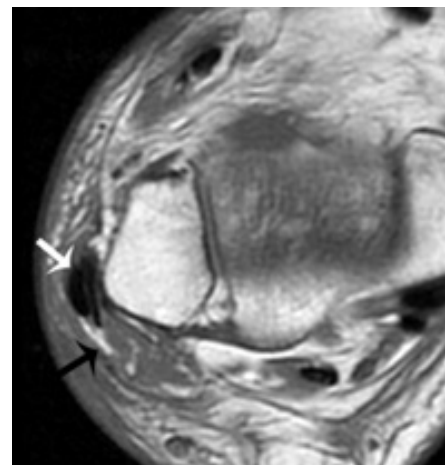

Figure 15 – Type II SPR injury. Axial MR PD-WI shows a tear of the SPR (black arrow) near its attachment in the fibula, causing dislocation of the peroneal tendons (white arrow). Diffuse edema of the soft tissues is also seen.

in athletes,²¹ when conservative treatment fails in non-athletic patients and in most cases of chronic instability.⁶⁴ Surgery involves SPR repair and correction of anatomical predisposing conditions, for example, deepening of a shallow fibular groove.⁶²

Intrasheath subluxation of the peroneals

In this condition, there is subluxation of one peroneal tendon over the other, under an intact SPR. Raikin described two types of lesions.⁶⁶ In type A, the peroneal tendons switch their relative positions and remain contained by a normal retinaculum. In type B lesions, subluxation of the PL tendon occurs through a longitudinal split within the PB tendon.⁶⁷ The SPR is also intact in this form.⁶⁶

Ethical disclosures / Divulgações Éticas

Conflicts of interest: The authors have no conflicts of interest to declare.

Conflitos de interesse: Os autores declaram não possuir conflitos de interesse.

Financing Support: This work has not received any contribution, grant or scholarship.

Suporte financeiro: O presente trabalho não foi suportado por nenhum subsídio ou bolsa.

Confidentiality of data: The authors declare that they have followed the protocols of their work center on the publication of data from patients.

Confidencialidade dos dados: Os autores declaram ter seguido os protocolos do seu centro de trabalho acerca da publicação dos dados de doentes.

Protection of human and animal subjects: The authors declare that the procedures followed were in accordance with the regulations of the relevant clinical research ethics committee and with those of the Code of Ethics of the World Medical Association (Declaration of Helsinki).

Proteção de pessoas e animais: Os autores declaram que os procedimentos seguidos estavam de acordo com os regulamentos estabelecidos pelos responsáveis da Comissão de Investigação Clínica e Ética e de acordo com a Declaração de Helsínquia da Associação Médica Mundial.

References

1. Dombek MF, Lamm BM, Saltrick K, et al. Peroneal tendon tears: a retrospective review. *J Foot Ankle Surg.* 2003;42:250-8.
2. Saxena A, Cassidy A. Peroneal tendon injuries: an evaluation of 49 tears in 41 patients. *J Foot Ankle Surg.* 2003;42:215-20.
3. Sharma A, Parekh SG. Pathologies of the peroneals: a review. *Foot Ankle Spec.* 2021;14:170-7.
4. Lugo-Pico JG, Kaiser JT, Sanchez RA, Ayier AA. Peroneal tendinosis and subluxation. *Clin Sports Med.* 2020;39:845-58.
5. Taljanovi MS, Alcalá JN, Gimber LH, et al. High-resolution US and MR imaging of peroneal tendon injuries. *Radiographics.* 2015;35:179-99.
6. Kumar Y, Alian A, Ahlawat S, et al. Peroneal tendon pathology: pre- and post-operative high resolution US and MR imaging. *Eur J Radiol.* 2017;92:132-44.
7. Strandring S, editor. *Gray's Anatomy: the anatomical basis of clinical practice.* 41th ed. Elsevier. 2016;1408-9.
8. Saupe N, Mengiardi B, Pfirrmann CWA, et al (2007) Anatomic variants associated with peroneal tendon disorders: MR imaging findings in volunteers with asymptomatic ankles. *Radiology.* 2007;242:509-17.
9. Bojanić I, Knežević I, Dimnjaković D. Importance of space-occupying anatomical variations in peroneal tendoscopy. *Foot ankle Int.* 2020;42:448-57.
10. Wang XT, Rosenberg ZS, Mechlin MB, Schweitzer ME. Normal variants and diseases of the peroneal tendons and superior peroneal retinaculum: MR imaging features. *Radiographics.* 2005;25:587-602.
11. Bilgili MG, Kaynak G, Botanlioğlu H, et al. Peroneus quartus: prevalence and clinical importance. *Arch Orthop Trauma Surg.* 2014;134:481-7.
12. Sobel M, Levy ME, Bohne WH. Congenital variations of the peroneus quartus muscle: an anatomic study. *Foot Ankle.* 1990;11:81-9.
13. Davda K, Malhotra K, O'Donnell P, et al. Peroneal tendon disorders. *EFORT Open Rev.* 2017;2:281-92.
14. Cheung YY, Rosenberg ZS, Ramsinghani R, et al. Peroneus quartus muscle: MR imaging features. *Radiology.* 1997;202:745-50.
15. Gomes M da R, Pinto AP, Fabián AA, et al. Insertional anatomy of peroneal brevis and longus tendon - a cadaveric study. *Foot Ankle Surg.* 2019;25:636-9.
16. Cecava ND, Campbell SE. Peroneus brevis tendon variant insertion on the calcaneus. *J Radiol Case Rep.* 2015;9:22-9.

Dynamic ultrasound of the ankle is the best imaging method to assess patients with suspected intrasheath subluxation since MRI studies may be normal.⁵

Conclusion

Peroneal tendons can show complex anatomical variants that can lead to tendon stress or, in other cases, be misdiagnosed as tendon tears. Furthermore, peroneal tendons can be affected by a spectrum of tendinopathies in athletes and non-athletic patients that can be disabling. MRI is an essential tool in evaluating the peroneal tendon complex by identifying its anatomical variations and injuries.

17. Lucas DE, Hyer CF, Berlet GC, Shockley JA. Anomalous peroneal tendon insertion masquerading as a retracted tendon tear: case report. *Foot ankle Int.* 2013;34:603-6.
18. Agha M, Abdelgawad MS, Gamal Aldeen N. Lateral ankle anatomical variants predisposing to peroneal tendon impingement. *Alexandria J Med.* 2018;54:619-26.
19. Desimpel J, Posadzy M, Vanhoenacker F. Imaging features of symptomatic hypertrophic tuberculum peroneum. *J Belgian Soc Radiol.* 2017;101:1-6.
20. Palmanovich E, Laver L, Brin YS, et al. Peroneus longus tear and its relation to the peroneal tubercle: A review of the literature. *Muscles Ligaments Tendons J.* 2011;1:153-60.
21. van Dijk PA, Miller D, Calder J, et al. The ESSKA-AFAS international consensus statement on peroneal tendon pathologies. *Knee Surgery, Sport Traumatol Arthrosc.* 2018;26:3096-107.
22. Lohrer H. Distal peroneus longus dislocation and pseudohypertrophy of the peroneal tubercle: a systematic review. *J Foot Ankle Surg.* 2019;58:969-73.
23. Hyer CF, Dawson JM, Philbin TM, et al. The peroneal tubercle: description, classification, and relevance to peroneus longus tendon pathology. *Foot ankle Int.* 2005;26:947-50.
24. Morrison WB, Carrino JA, Schweitzer ME, et al. Subtendinous bone marrow edema patterns on MR images of the ankle. *Am J Roentgenol.* 2001;176:1149-54.
25. Bianchi S, Martinoli C, Gaignot C, et al. Ultrasound of the ankle: anatomy of the tendons, bursae, and ligaments. *Semin Musculoskelet Radiol.* 2005;9:243-59.
26. Aparisi Gómez MP, Aparisi F, Bartoloni A, et al. Anatomical variation in the ankle and foot: from incidental finding to inductor of pathology. Part II: midfoot and forefoot. *Insights Imaging.* 2019;10:69.
27. Sammarco VJ, Cuttica DJ, Sammarco GJ. Lasso stitch with peroneal retinaculoplasty for repair of fractured os peroneum: a report of two cases. *Clin Orthop Relat Res.* 2010;468:1012-7.
28. Bessette BJ, Hodge JC. Diagnosis of the acute os peroneum fracture. *Singapore Med J.* 1998;39:326-7.
29. Bianchi S, Bortolotto C, Draghi F. Os peroneum imaging: normal appearance and pathological findings. *Insights Imaging.* 2017;8:59-68.
30. Sobel M, Pavlov H, Geppert MJ, et al. Painful os peroneum syndrome: a spectrum of conditions responsible for plantar lateral foot pain. *Foot ankle Int.* 1994;15:112-24.
31. Van Dijk PAD, Kerkhoffs GMMJ, Chiodo C, Digiovanni CW. Chronic disorders of the peroneal tendons: current concepts review of the literature. *J Am Acad Orthop Surg.* 2019;27:590-8.
32. Hallinan JTPD, Wang W, Pathria MN, et al. The peroneus longus muscle and tendon: a review of its anatomy and pathology. *Skeletal Radiol.* 2019;48:1329-44.
33. Slater HK. Acute Peroneal Tendon Tears. *Foot Ankle Clin.* 2007;12:659-74.
34. Scanlan RL, Gehl RS. Peroneal tendon injuries. *Clin Podiatr Med Surg.* 2002;19:419-31.
35. Giza E, Mak W, Wong SE, et al. A clinical and radiological study of peroneal tendon pathology. *Foot Ankle Spec.* 2013;6:417-21.
36. McCriskin BJ. Management and prevention of acute and chronic lateral ankle instability in athletic patient populations. *World J Orthop.* 2015;6:161.
37. Lin DJ, Alaia EF, Rossi IM. Anteroposterior radiograph of the ankle with cross-sectional imaging correlation AP radiograph MR imaging ankle correlation fracture injury variant. *Magn Reson Imaging Clin NA.* 2019;27:701-19.

38. Truong DT, Dussault RG, Kaplan PA. Fracture of the os peroneum and rupture of the peroneus longus tendon as a complication of diabetic neuropathy. *Skeletal Radiol.* 1995;24:626-8.
39. Danna NR, Brodsky JW. Diagnosis and operative treatment of peroneal tendon tears. *Foot Ankle Orthop.* 2020;5:247301142091040.
40. Park HJ, Cha SD, Kim HS, et al. Reliability of MRI findings of peroneal tendinopathy in patients with lateral chronic ankle instability. *Clin Orthop Surg.* 2010;2:237-43.
41. Roster B, Michelier P, Giza E. Peroneal tendon disorders. *Clin Sports Med.* 2015;34:625-41.
42. Bahad SR, Kane JM. Peroneal tendon pathology: treatment and reconstruction of peroneal tears and instability. *Orthop Clin North Am.* 2020;51:121-30.
43. Philbin TM, Landis GS, Smith B. Peroneal tendon injuries. *J Am Acad Orthop Surg.* 2009;17:306-17.
44. Krause JO, Brodsky JW. Peroneus brevis tendon tears: pathophysiology, surgical reconstruction, and clinical results. *Foot ankle Int.* 1998;19:271-9.
45. Lamm BM, Myers DT, Dombek M, et al. Magnetic resonance imaging and surgical correlation of peroneus brevis tears. *J Foot Ankle Surg.* 2004;43:30-6.
46. Park HJ, Lee SY, Kim E, et al. Peroneal tendon pathology evaluation using the oblique sagittal plane in ankle MR imaging. *Acta radiol.* 2016;57:620-6.
47. O'Neil JT, Pedowitz DI, Kerbel YE, et al. Peroneal tendon abnormalities on routine magnetic resonance imaging of the foot and ankle. *Foot Ankle Int.* 2016;37:743-7.
48. Costa CR, Morrison WB, Carrino JA, Raiken SM. MRI of an intratendinous ganglion cyst of the peroneus brevis tendon. *Am J Roentgenol.* 2003;181:890-1.
49. Kim SK, Park JM, Choi JE, et al. Intratendinous ganglion cyst of the semimembranosus tendon. *Br J Radiol.* 2010;83:e79-e82.
50. Kumar D, Sodavarapu P, Salaria AK, et al. Recurrent ganglion cyst in peroneus longus. *Cureus.* 2020;12:e7972.
51. Bancroft LW, Peterson JJ, Kransdorf MJ. Imaging of soft tissue lesions of the foot and ankle. *Radiol Clin North Am.* 2008;46:1093-103.
52. Marano AA, Therattil PJ, Ajibade D V, Datiashvili RO. Ganglion cyst of the peroneus longus. *Eplasty.* 2015;15:ic20.
53. Park HJ, Lee SY, Kim E, et al. Peroneal tendon pathology evaluation using the oblique sagittal plane in ankle MR imaging. *Acta Radiol.* 2016;57:620-6.
54. Federer AE, Steele JR, Dekker TJ, et al. Tendonitis and tendinopathy: what are they and how do they evolve? *Foot Ankle Clin.* 2017;22:665-76.
55. Rosenberg ZS, Beltran J, Bencardino JT. From the RSNA refresher courses: MR imaging of the ankle and foot. *Radiographics.* 2000;20:153-79.
56. Falek A, Niemunis-Sawicka J, Wrona K, et al. Pigmented villonodular synovitis. *Folia Med Cracov.* 2018;58:93-104.
57. Schweitzer KM, Parekh SG. Pigmented villonodular synovitis of the ankle: an anterior-posterior technique for excision. *Foot Ankle Spec.* 2013;6:232-5.
58. Muramatsu K, Iwanaga R, Tominaga Y, et al. Diffuse pigmented villonodular synovitis around the ankle. *J Am Podiatr Med Assoc.* 2018;108:140-4.
59. Murai NO, Teniola O, Wang WL, Amini B. Bone and Soft Tissue Tumors About the Foot and Ankle. *Radiol Clin North Am.* 2018;56:917-34.
60. Brien EW, Sacoman DM, Mirra JM. Pigmented villonodular synovitis of the foot and ankle. *Foot ankle Int.* 2004;25:908-13.
61. Murphey MD, Rhee JH, Lewis RB, et al. Pigmented villonodular synovitis: radiologic-pathologic correlation. *Radiographics.* 2008;28:1493-518.
62. Safavi KS, Ratnasingam S, Janney CF. Chronic peroneal tendon dislocation: a case report. *Mil Med.* 2020;185:E1882-6.
63. Mason RB, Henderson JP. Traumatic peroneal tendon instability. *Am J Sports Med.* 1997;24:652-8.
64. Espinosa N, Maurer MA. Peroneal tendon dislocation. *Eur J Trauma Emerg Surg.* 2015;41:631-7.
65. Oden RR. Tendon injuries about the ankle resulting from skiing. *Clin Orthop Relat Res.* 1987;63-9.
66. Raikin SM, Elias I, Nazarian LN. Intratheath subluxation of the peroneal tendons. *J Bone Jt Surg - Ser A.* 2008;90:992-9.
67. Guelfi M, Vega J, Malagelada F, et al. Tendoscopic treatment of peroneal intratheath subluxation: a new subgroup with superior peroneal retinaculum injury. *Foot ankle Int.* 2018;39:542-50.